Supra épineux – Vaisseau Conception



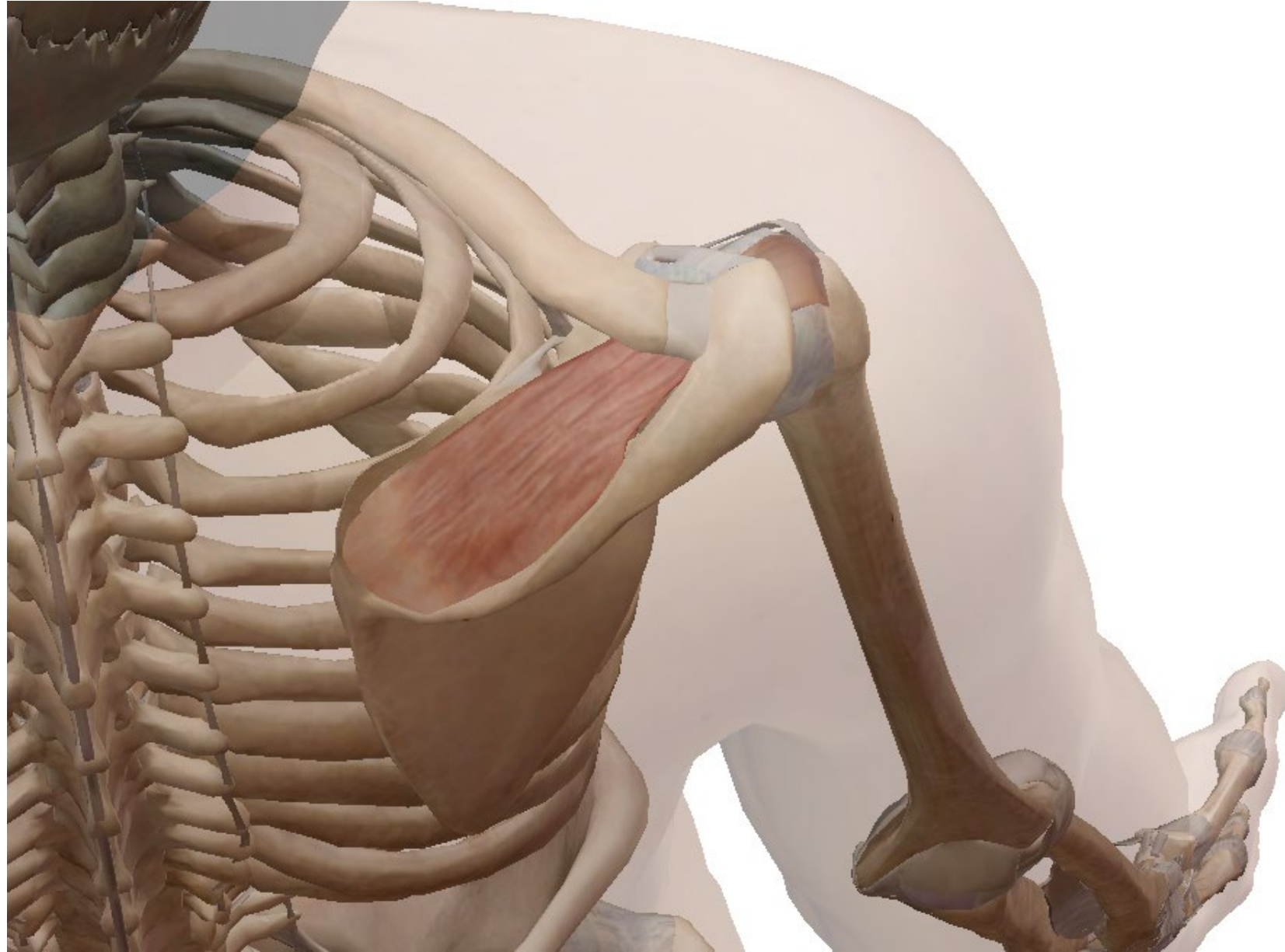

Grand Rond – Vaisseau Gouverneur



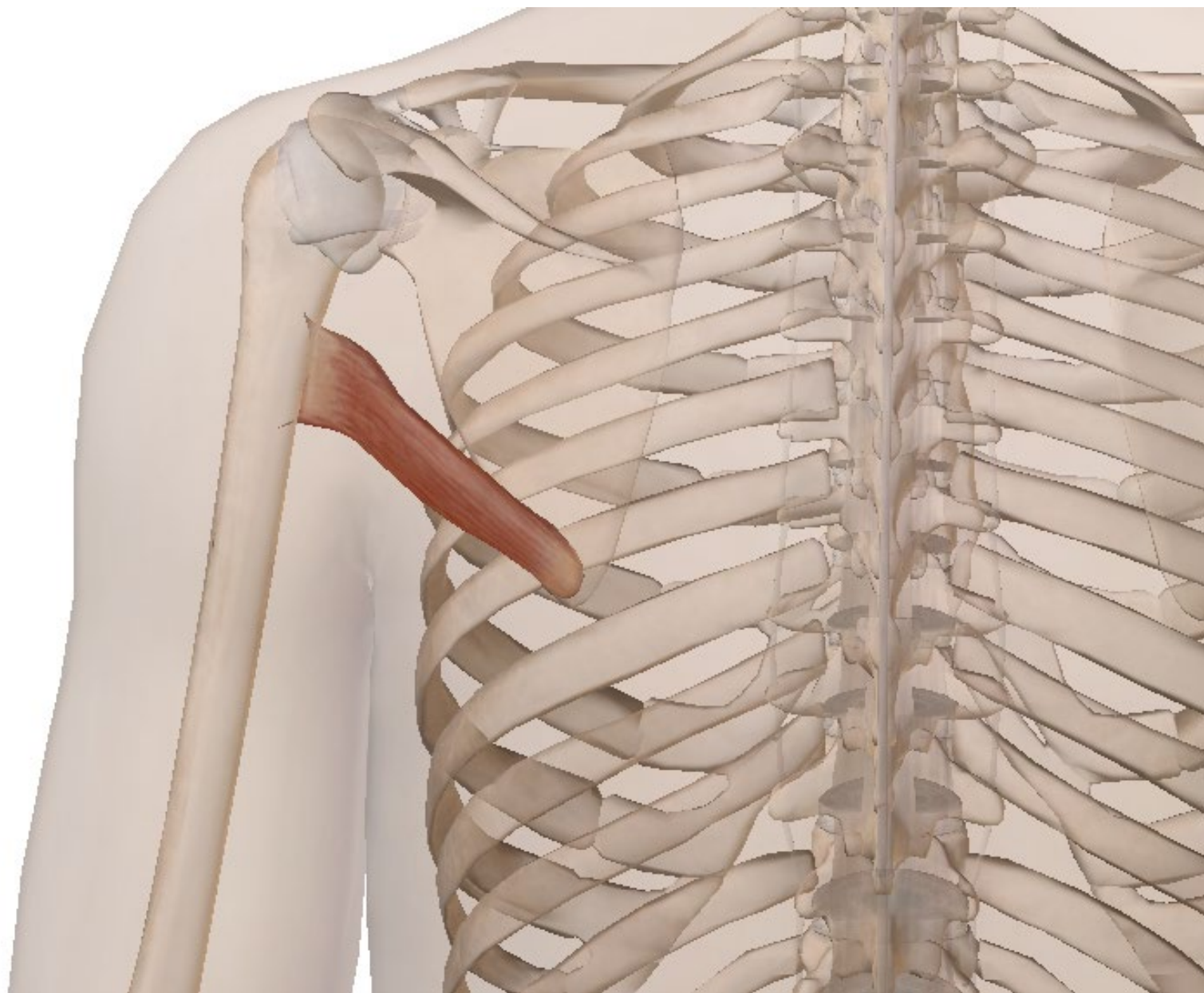

Grand Pectoral Claviculaire - Estomac



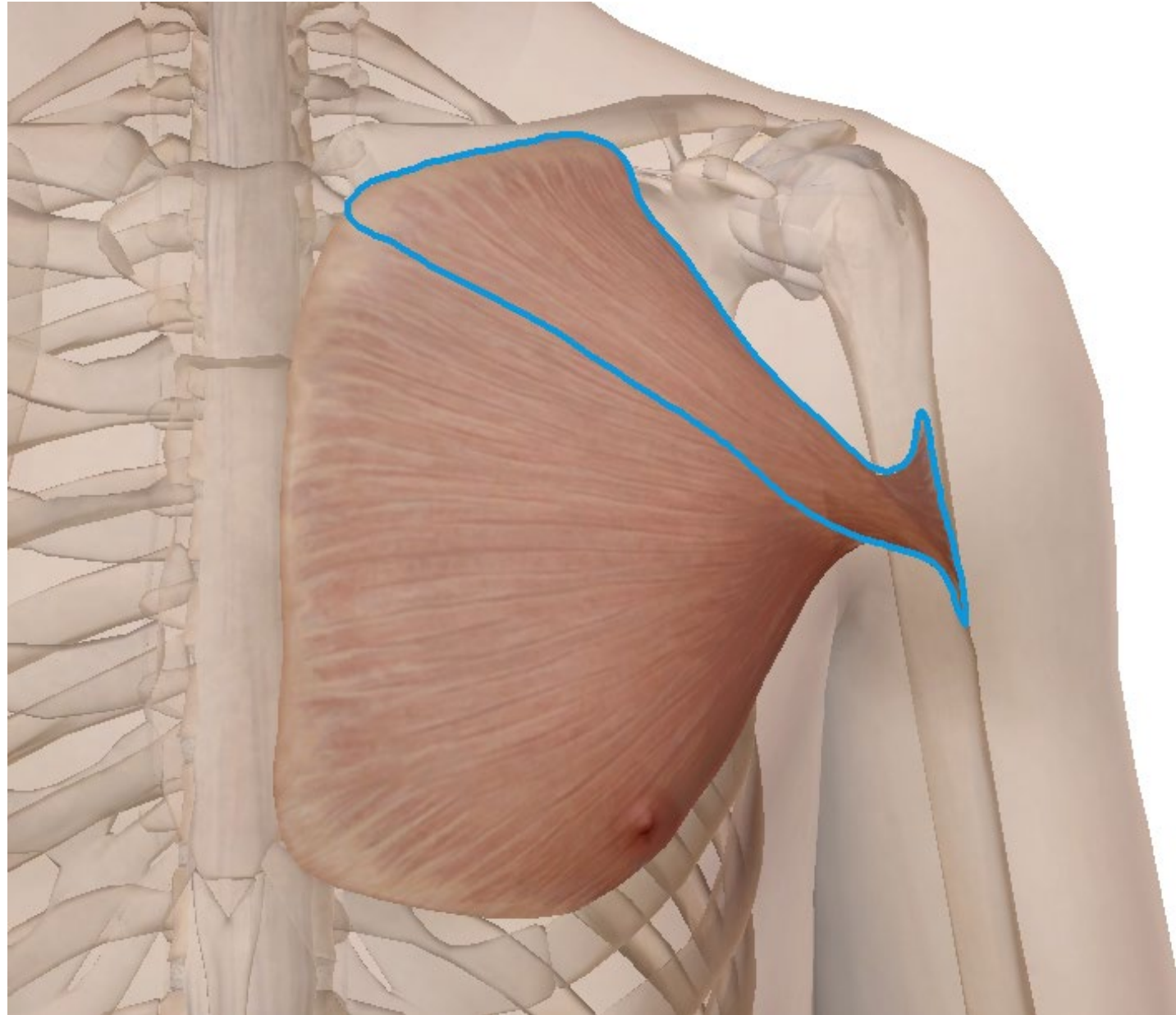

Grand Dorsal - Rate



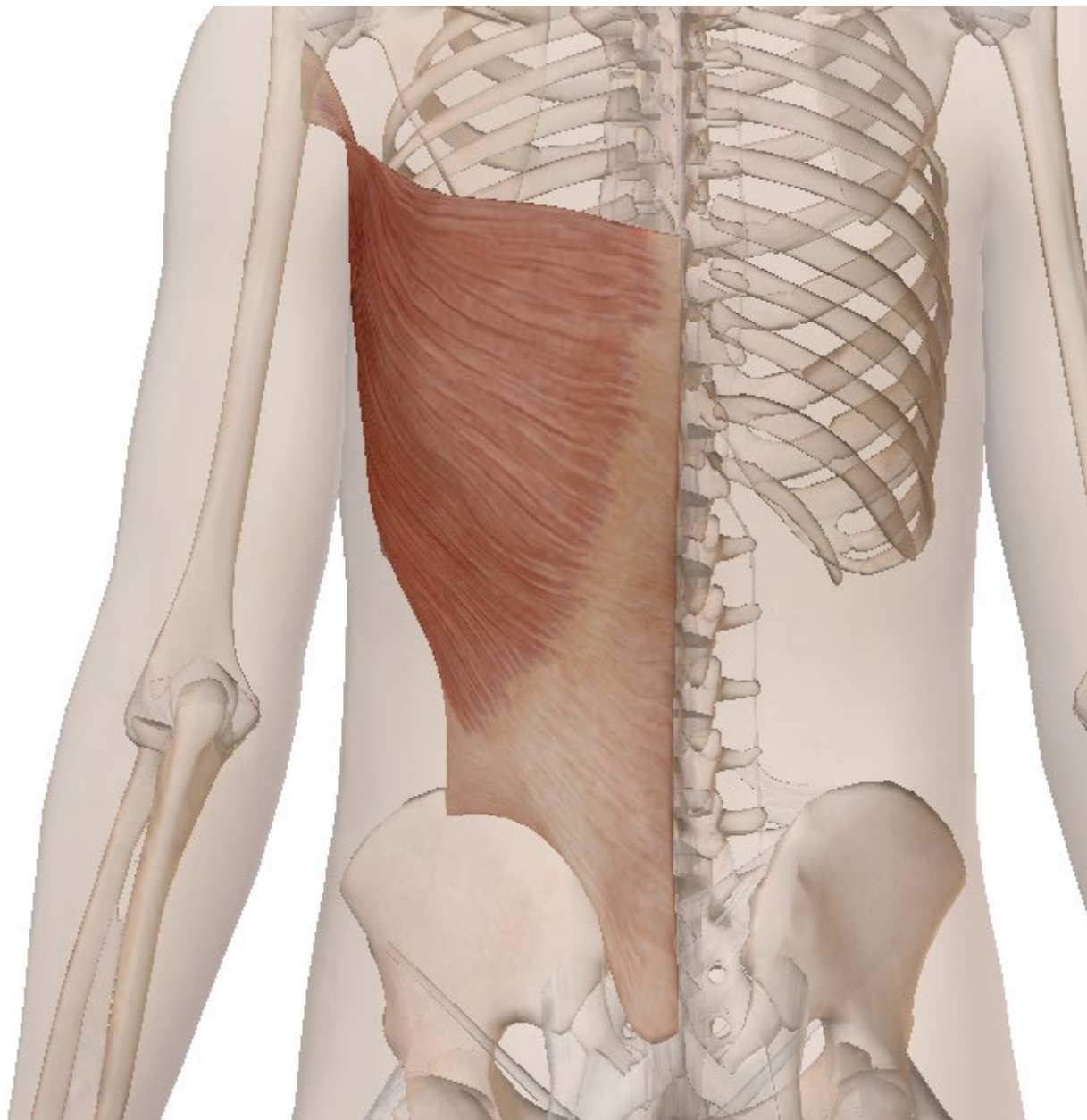

Subscapulaire - Coeur



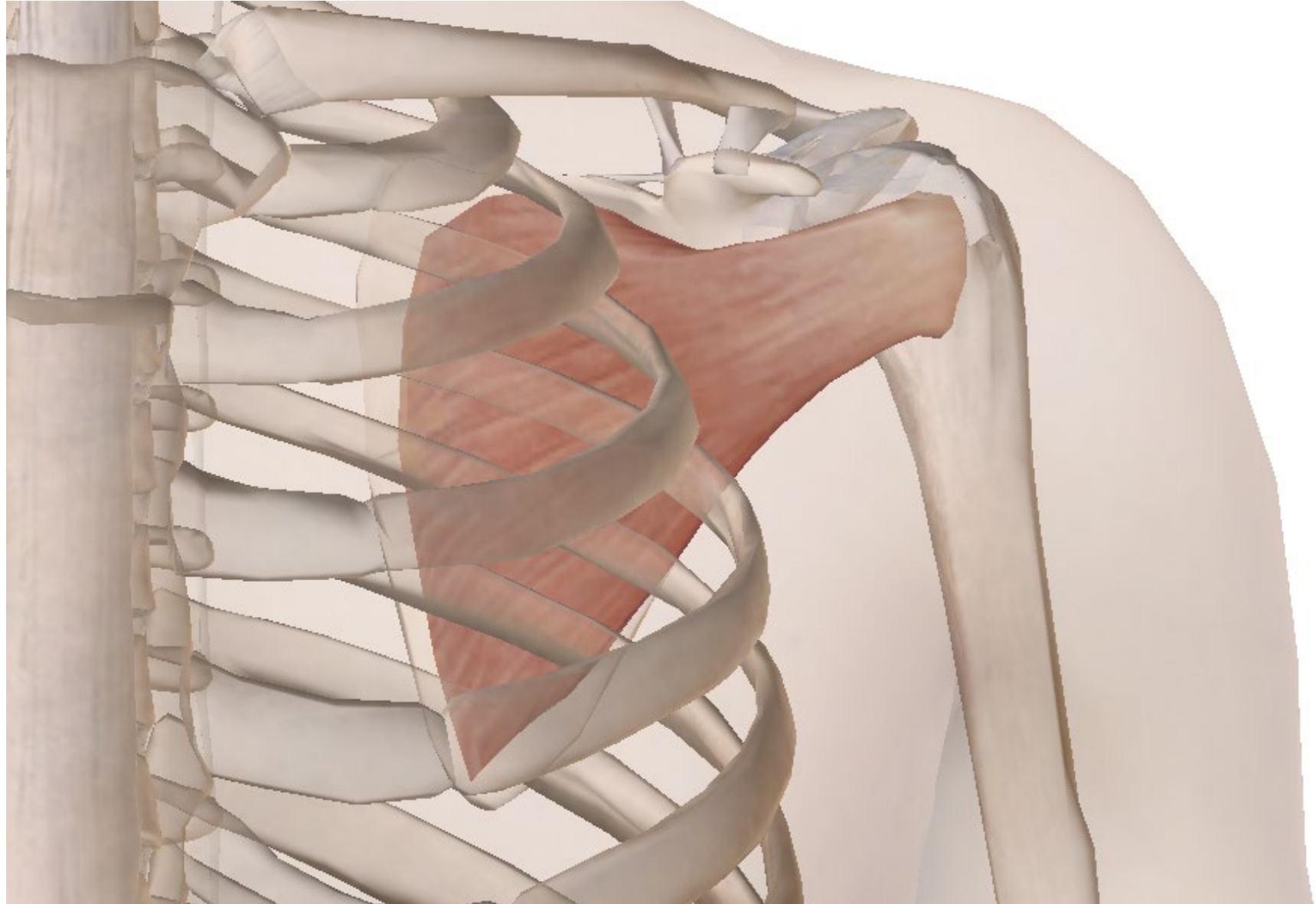

Quadriceps fémoral – Intestin Grêle



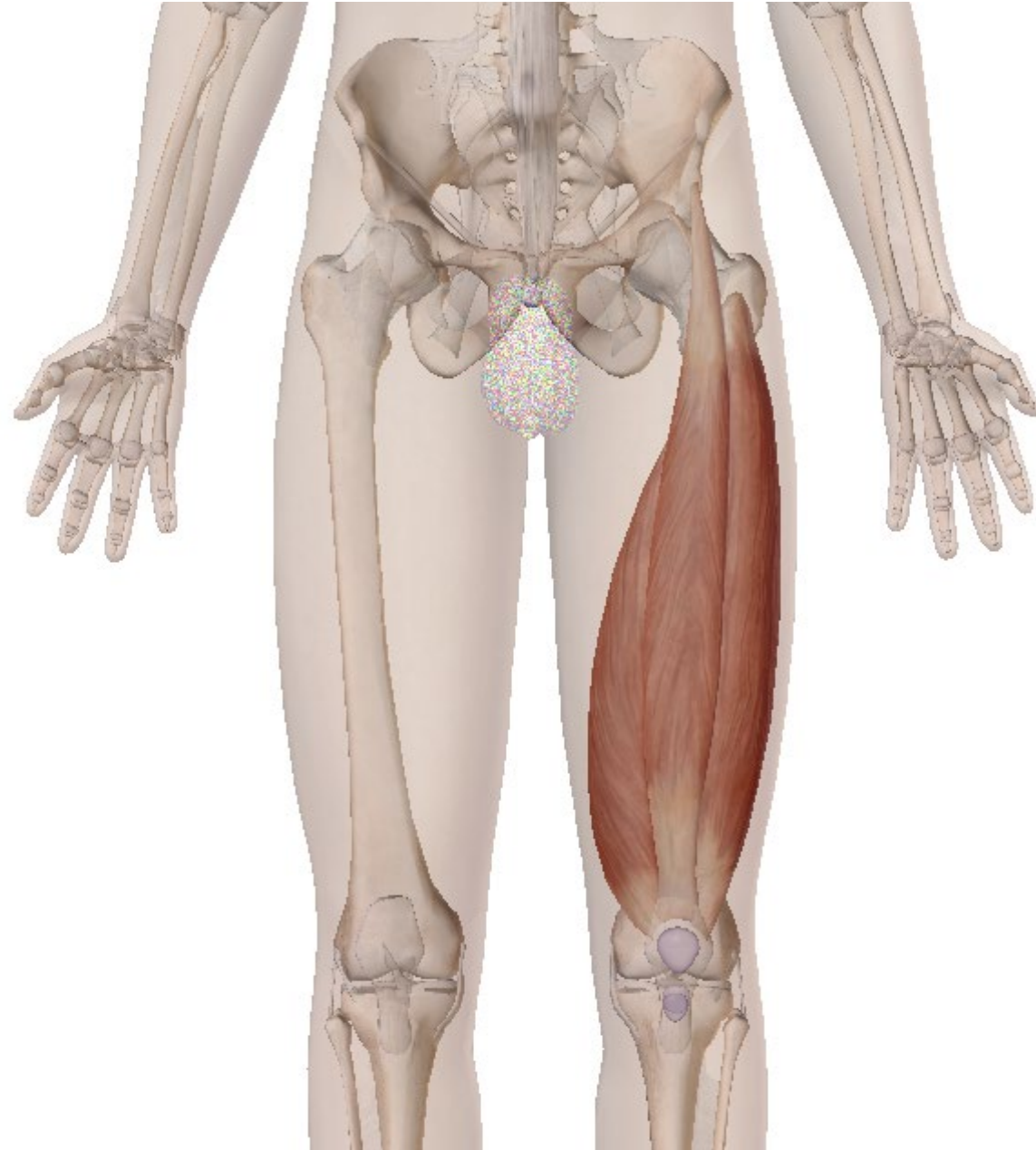

Fibulaires - Vessie



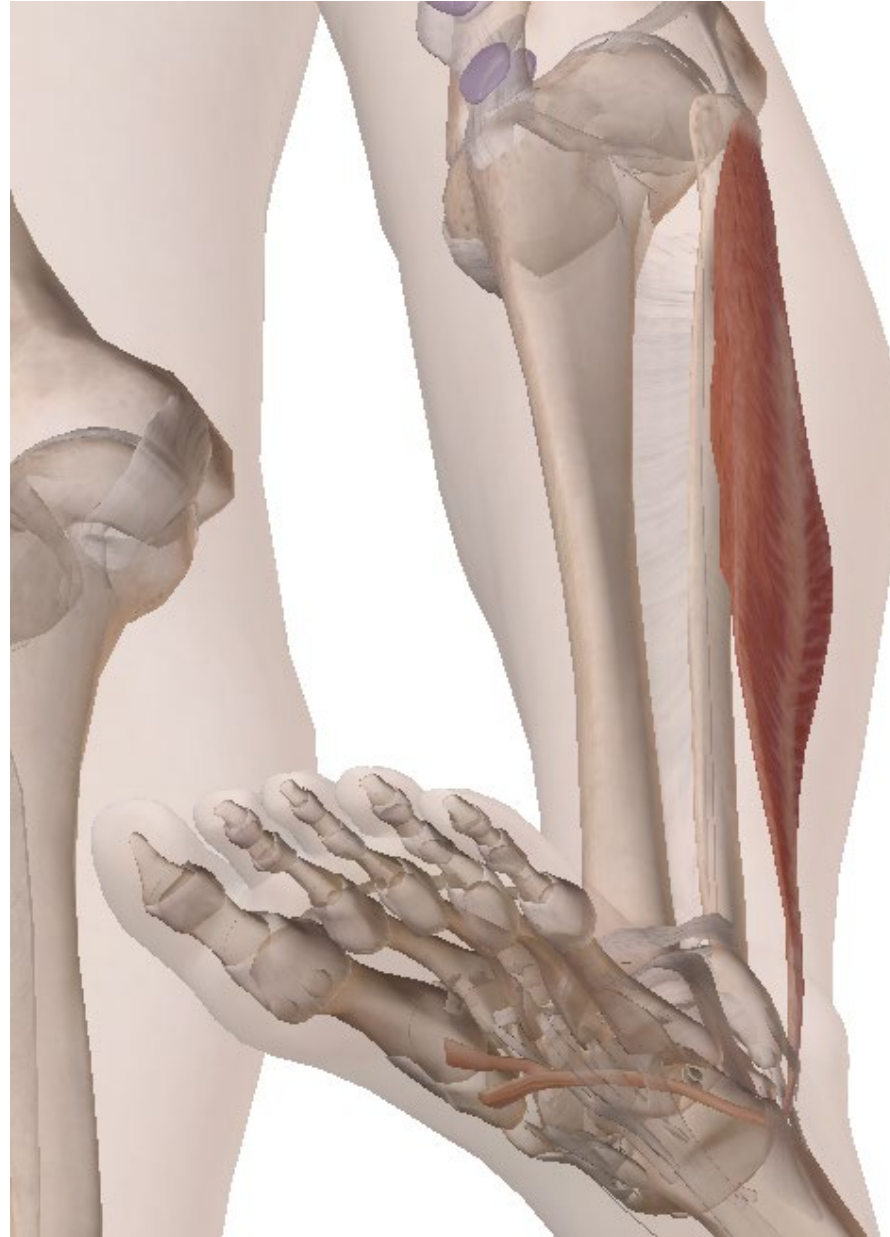

Grand Psoas - Rein



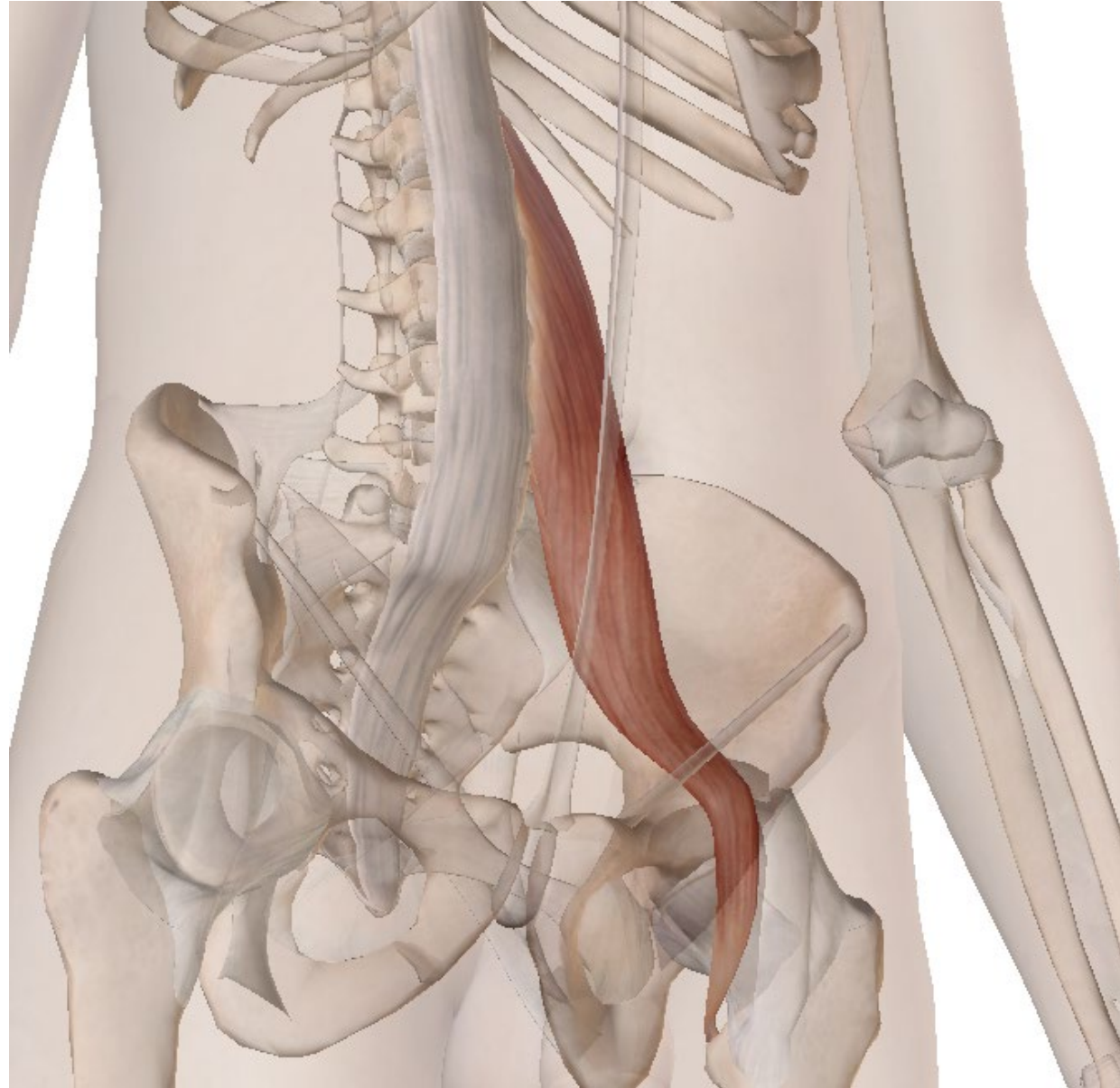

Moyen Glutéal – Maître du coeur



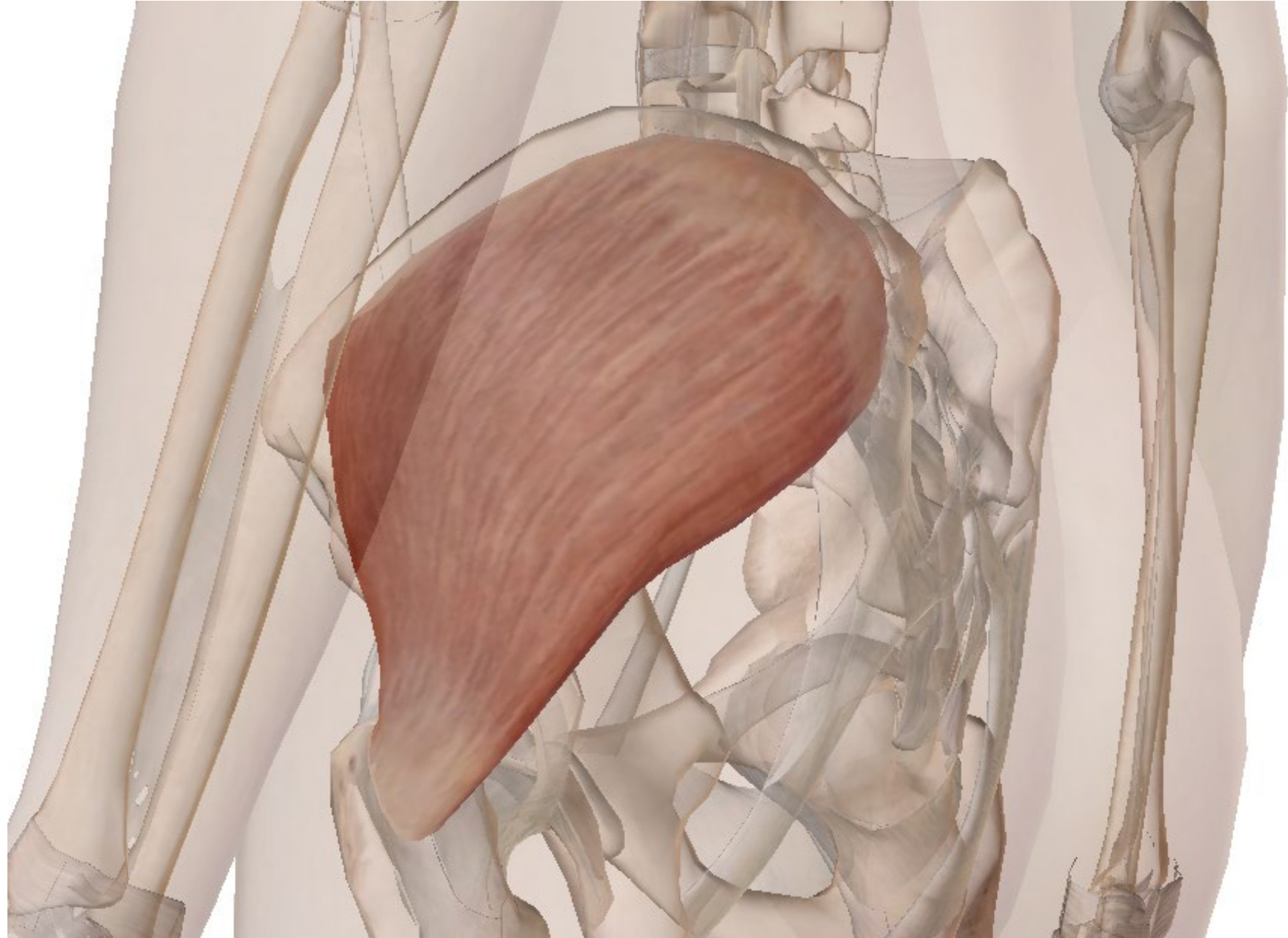



Petit Rond – Triple Réchauffeur



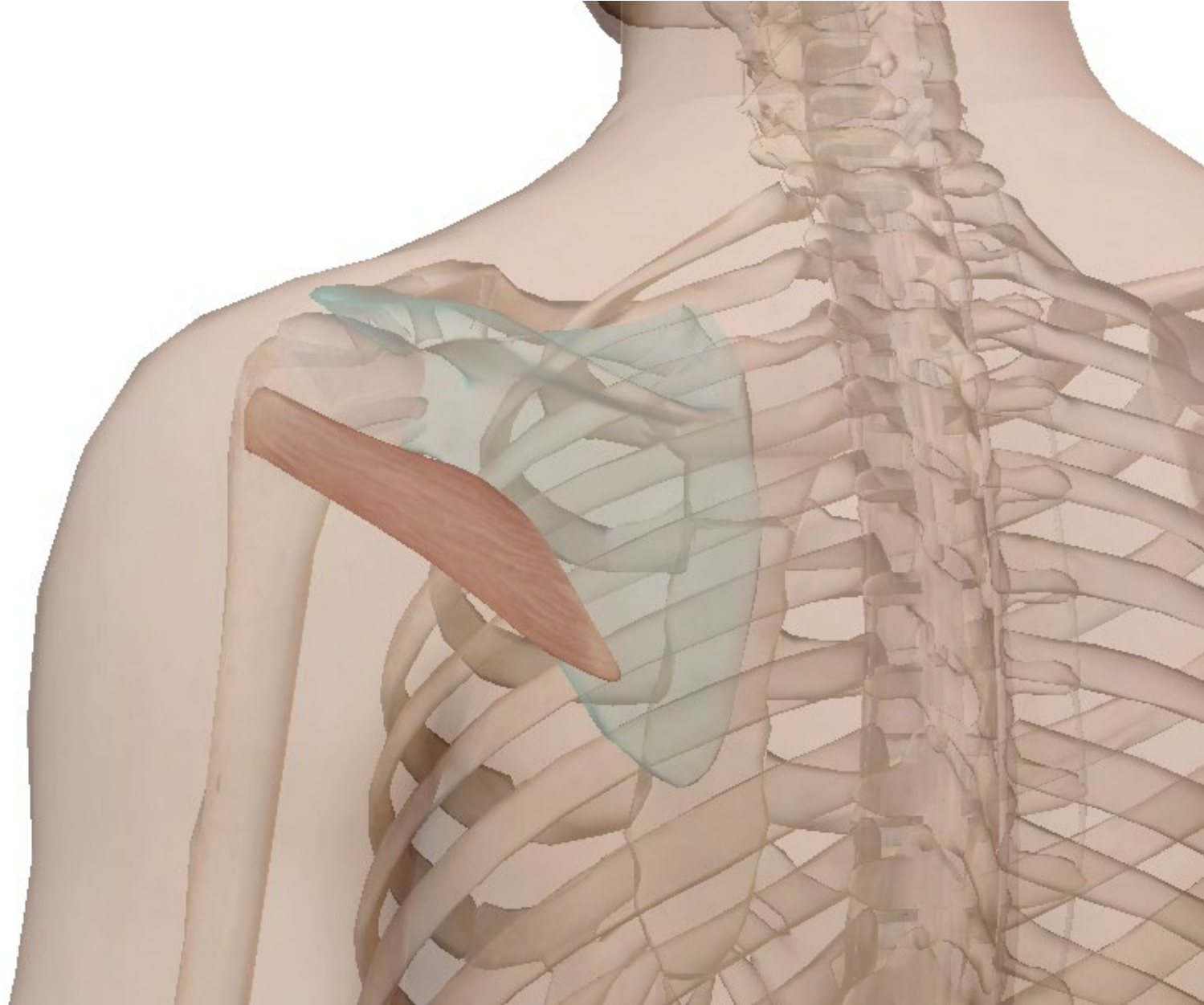

Deltoïde Antérieur – Vésicule Biliaire



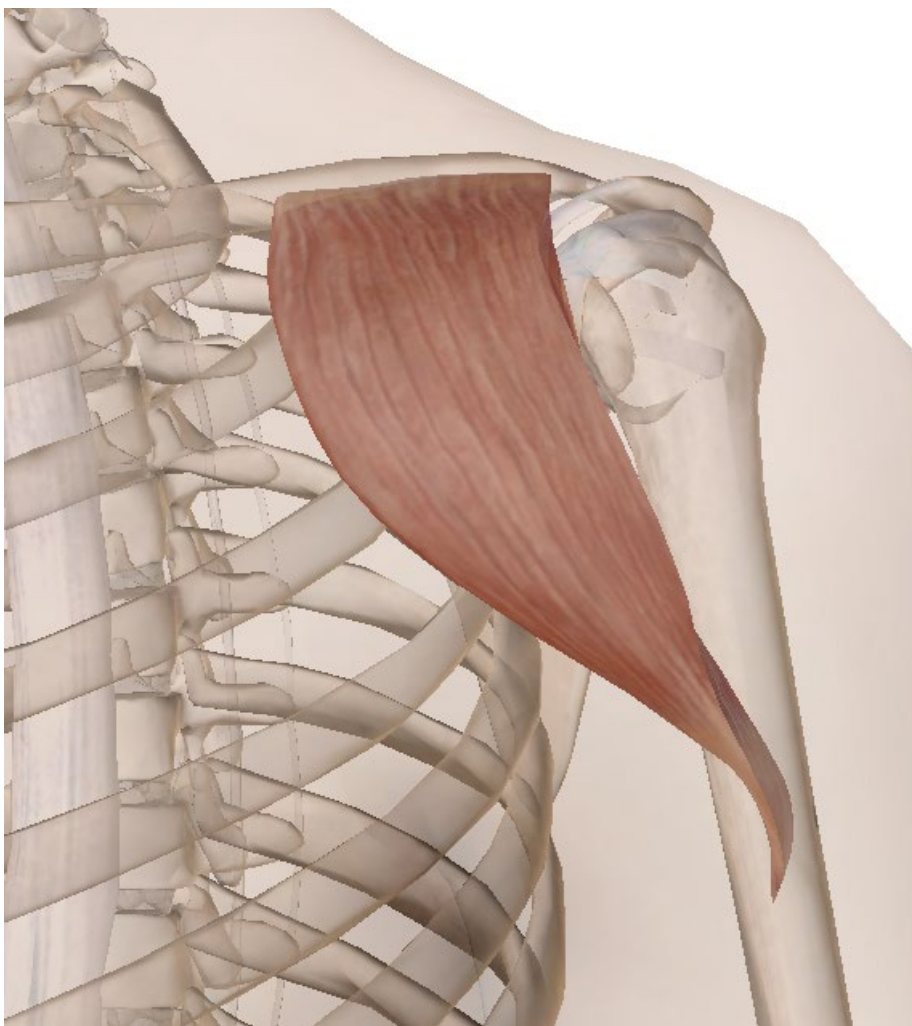

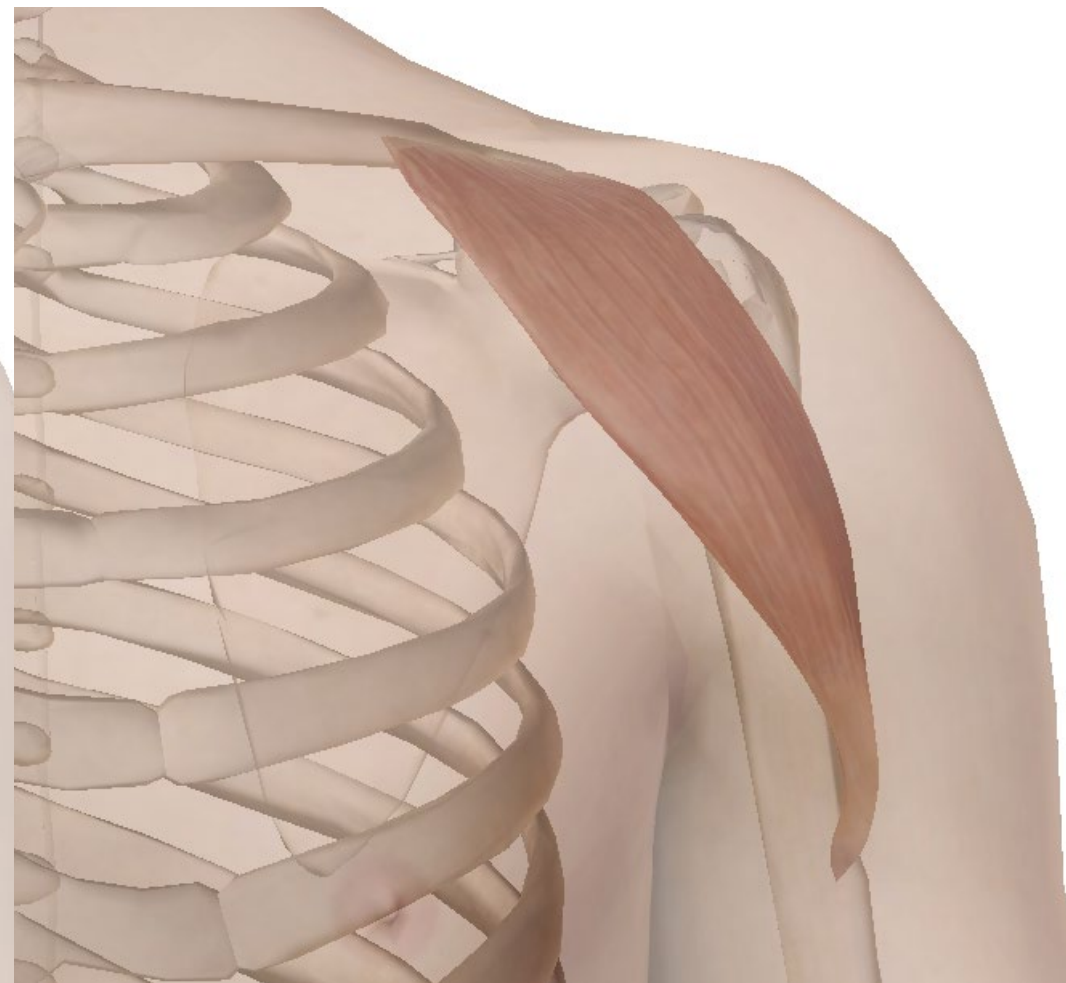

Grand Pectoral Sternal - Foie



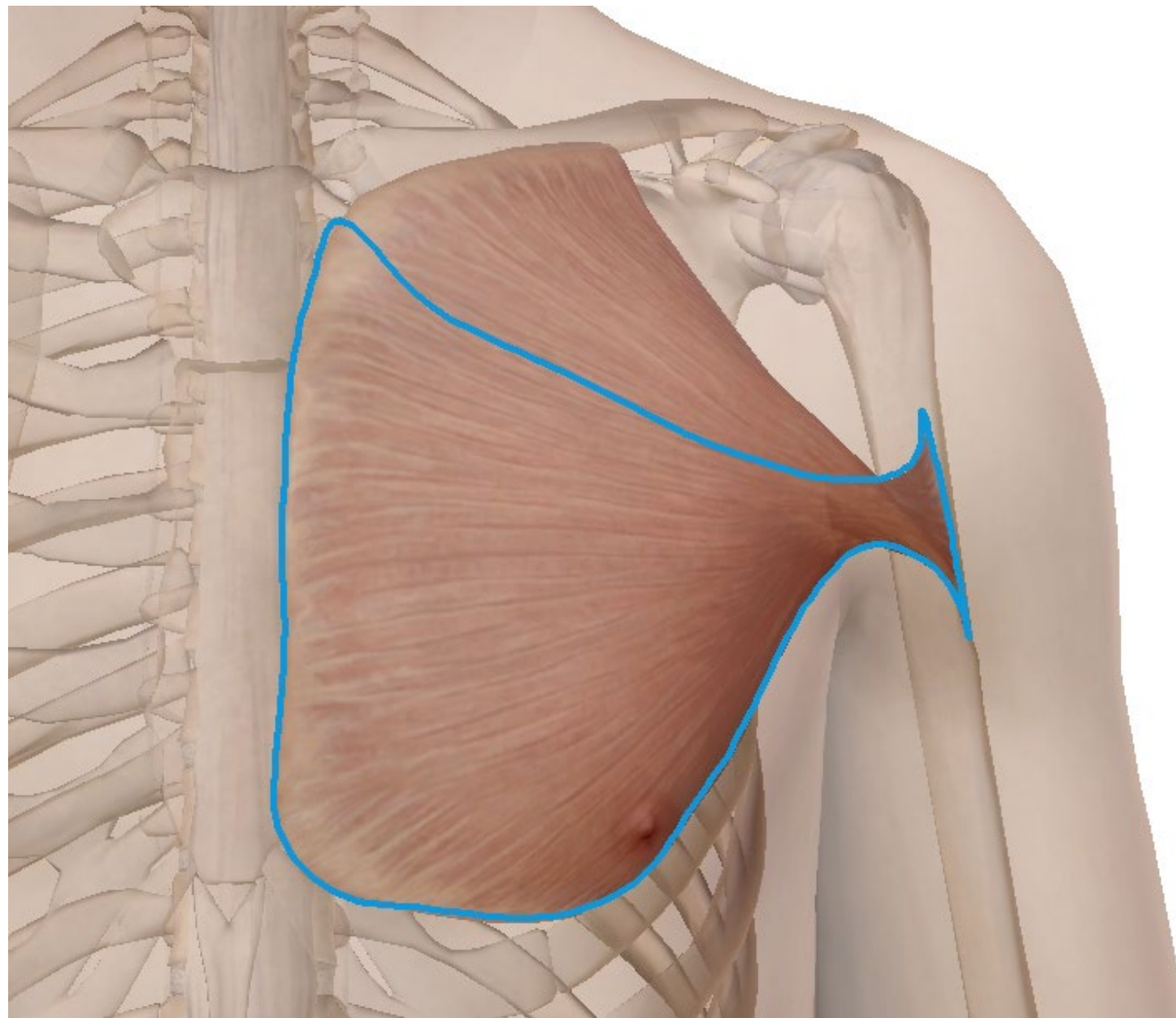



Dentelé Antérieur - Poumon



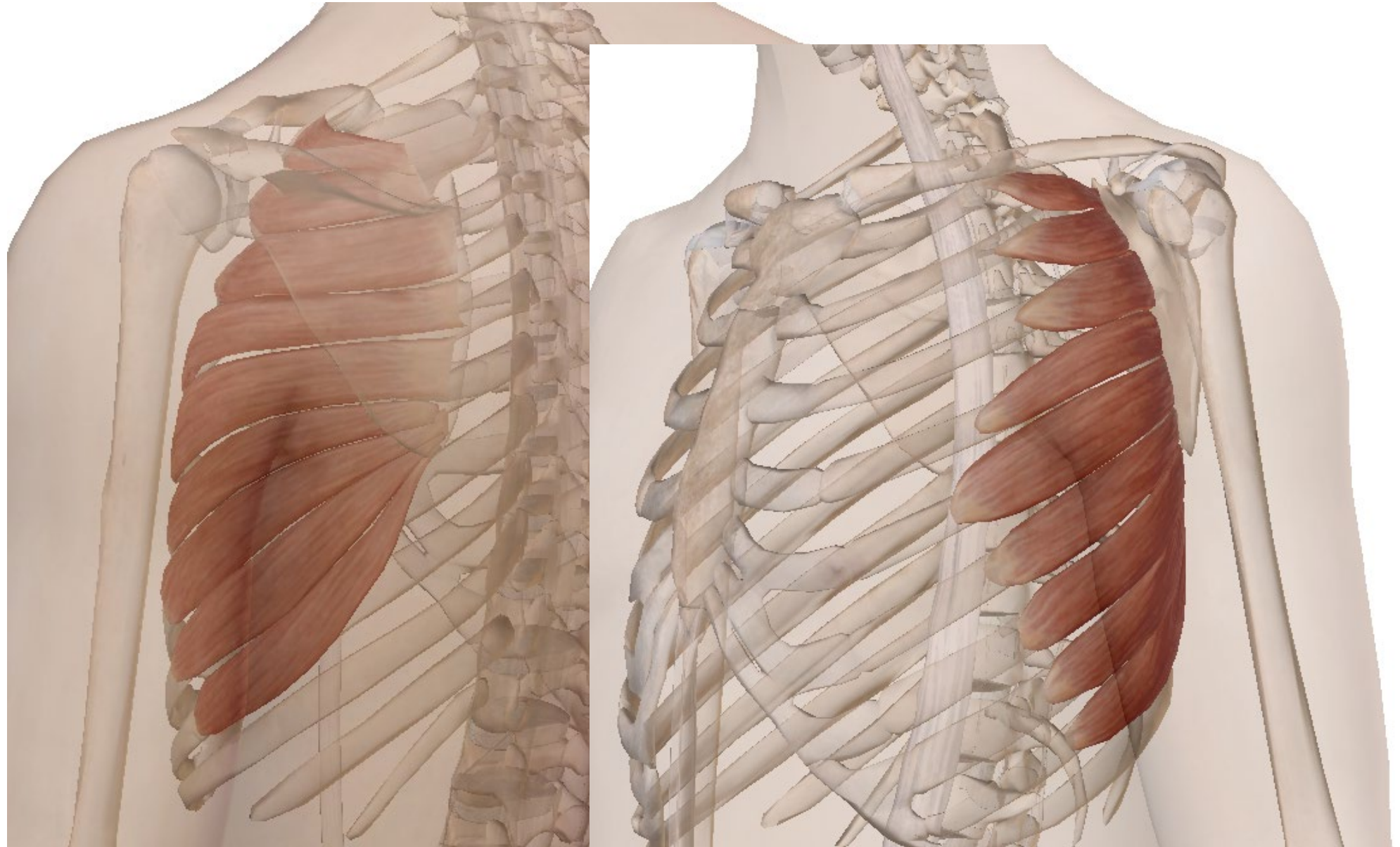



Tenseur du Fascia Lata – Gros Intestin

