Supra épineux – Vaisseau Conception



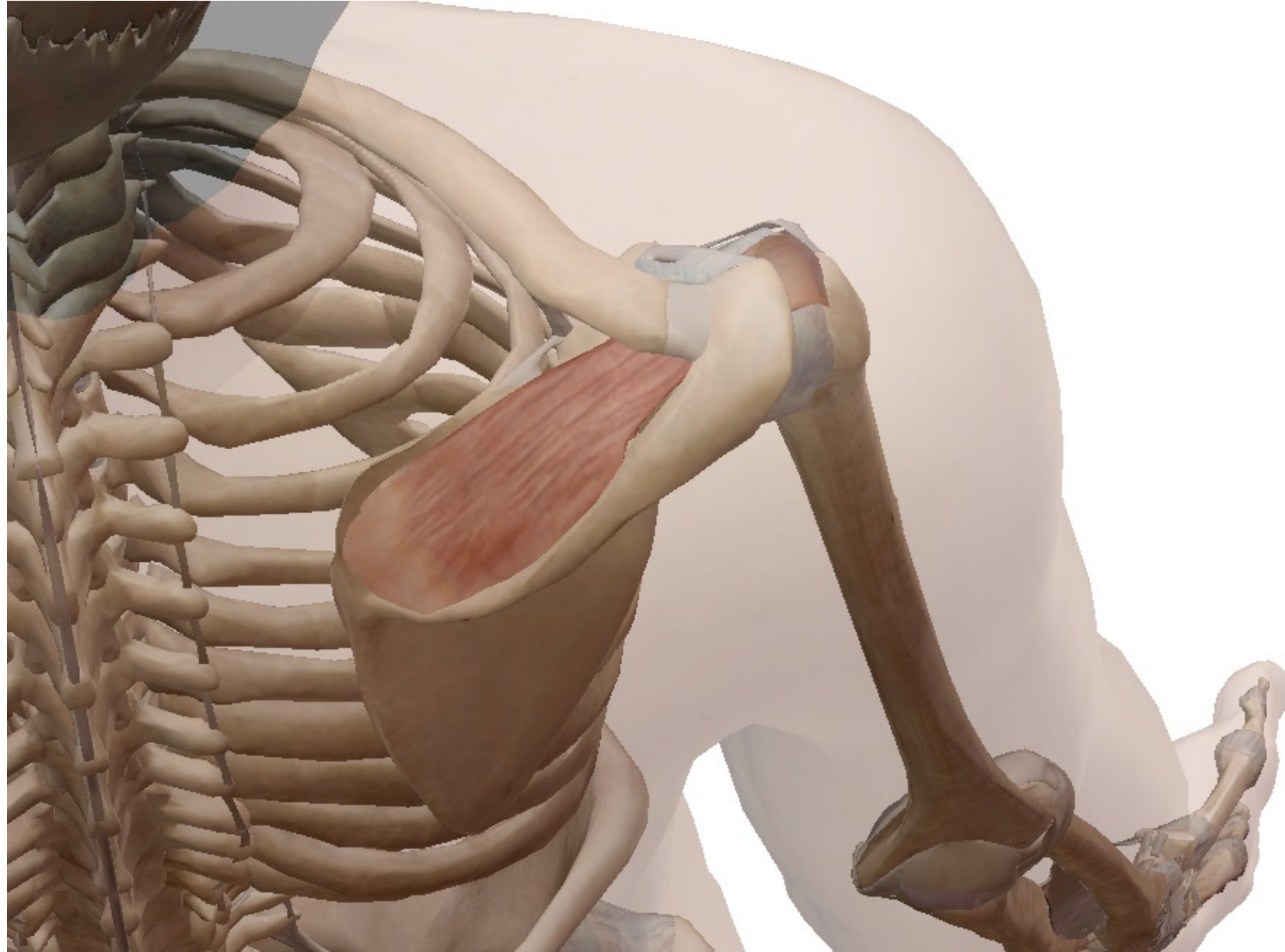

Grand Rond – Vaisseau Gouverneur



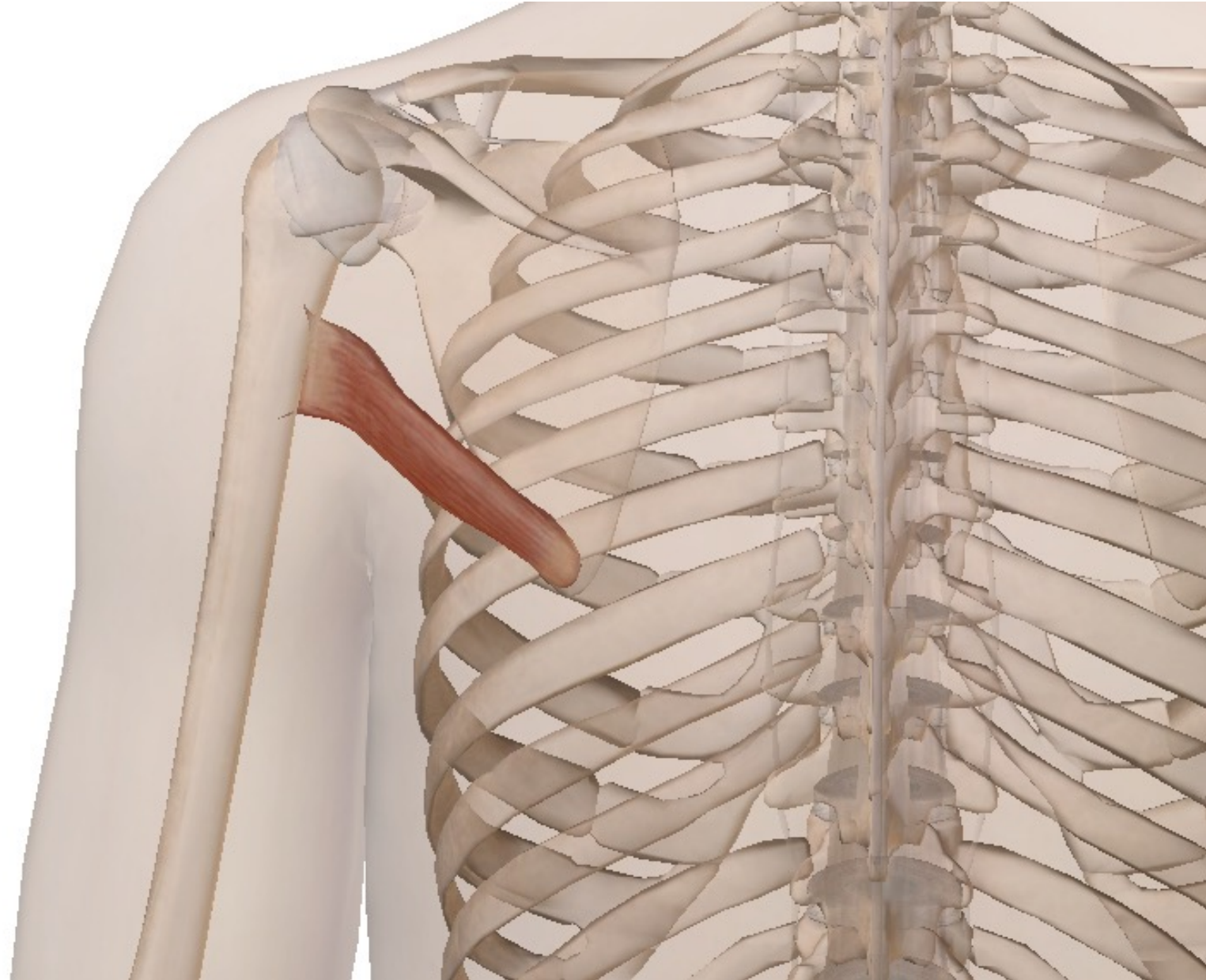

Grand Pectoral Claviculaire - Estomac



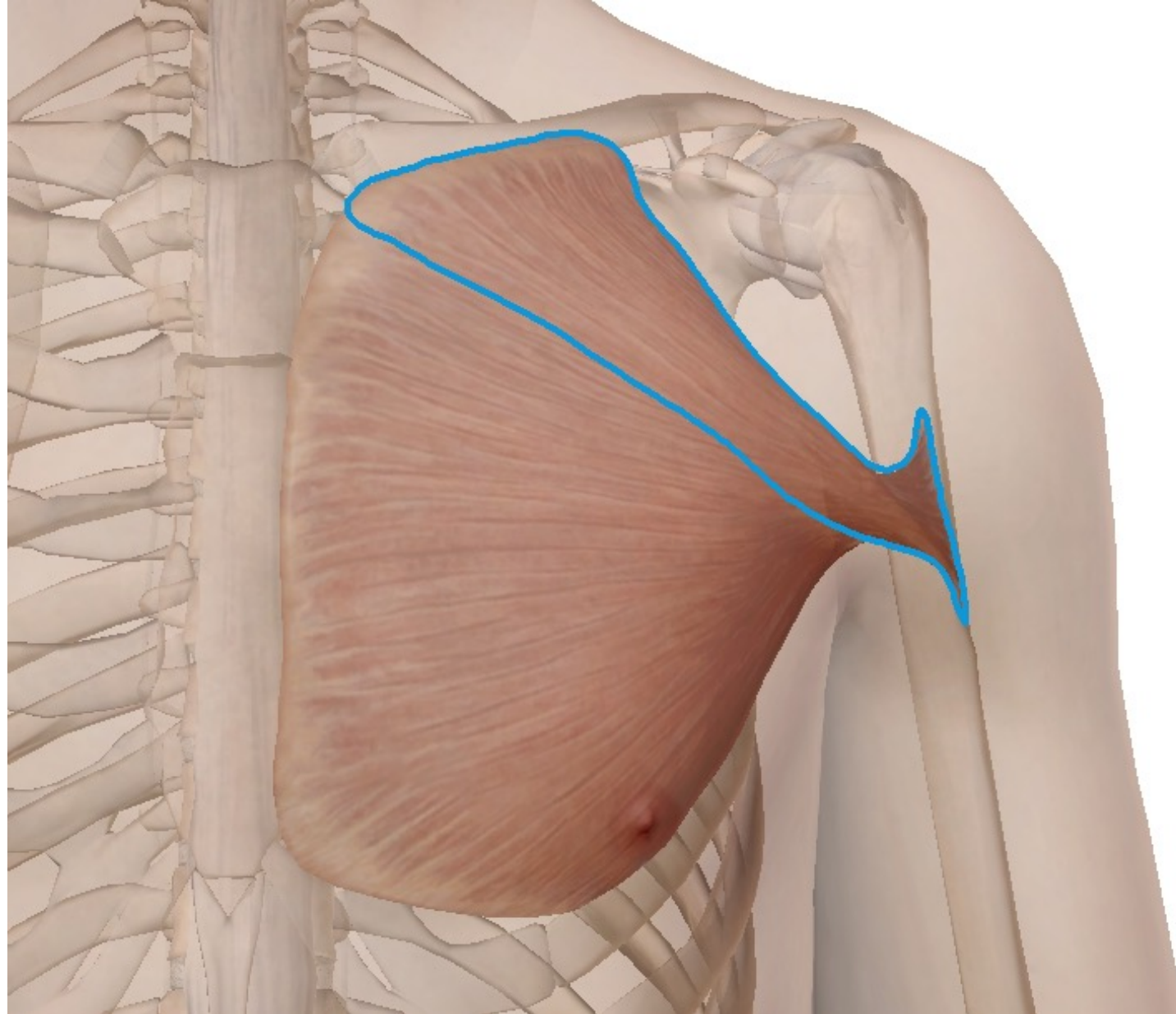

Grand Dorsal - Rate



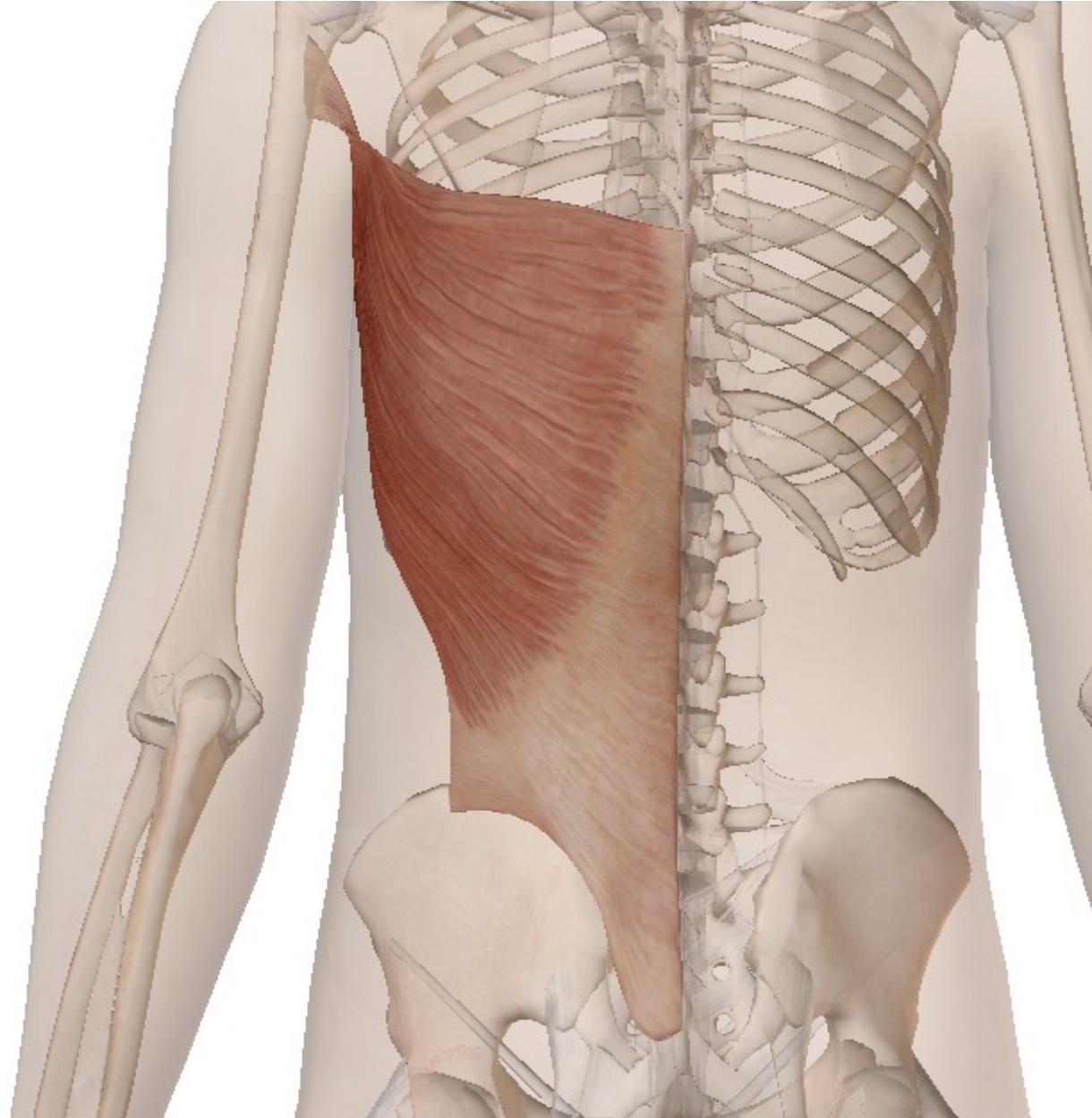

Subscapulaire - Coeur



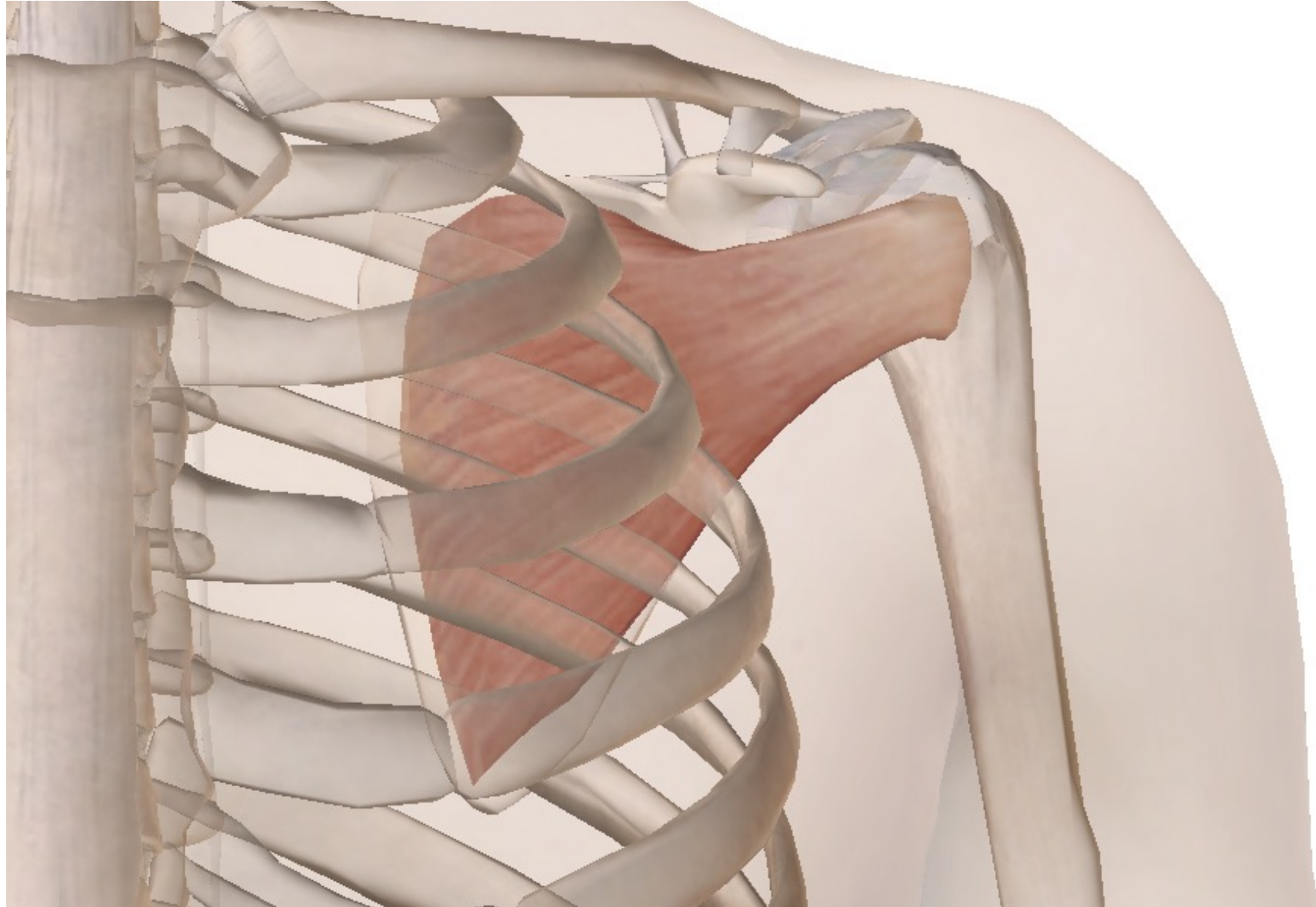



Quadriceps fémoral – Intestin Grêle



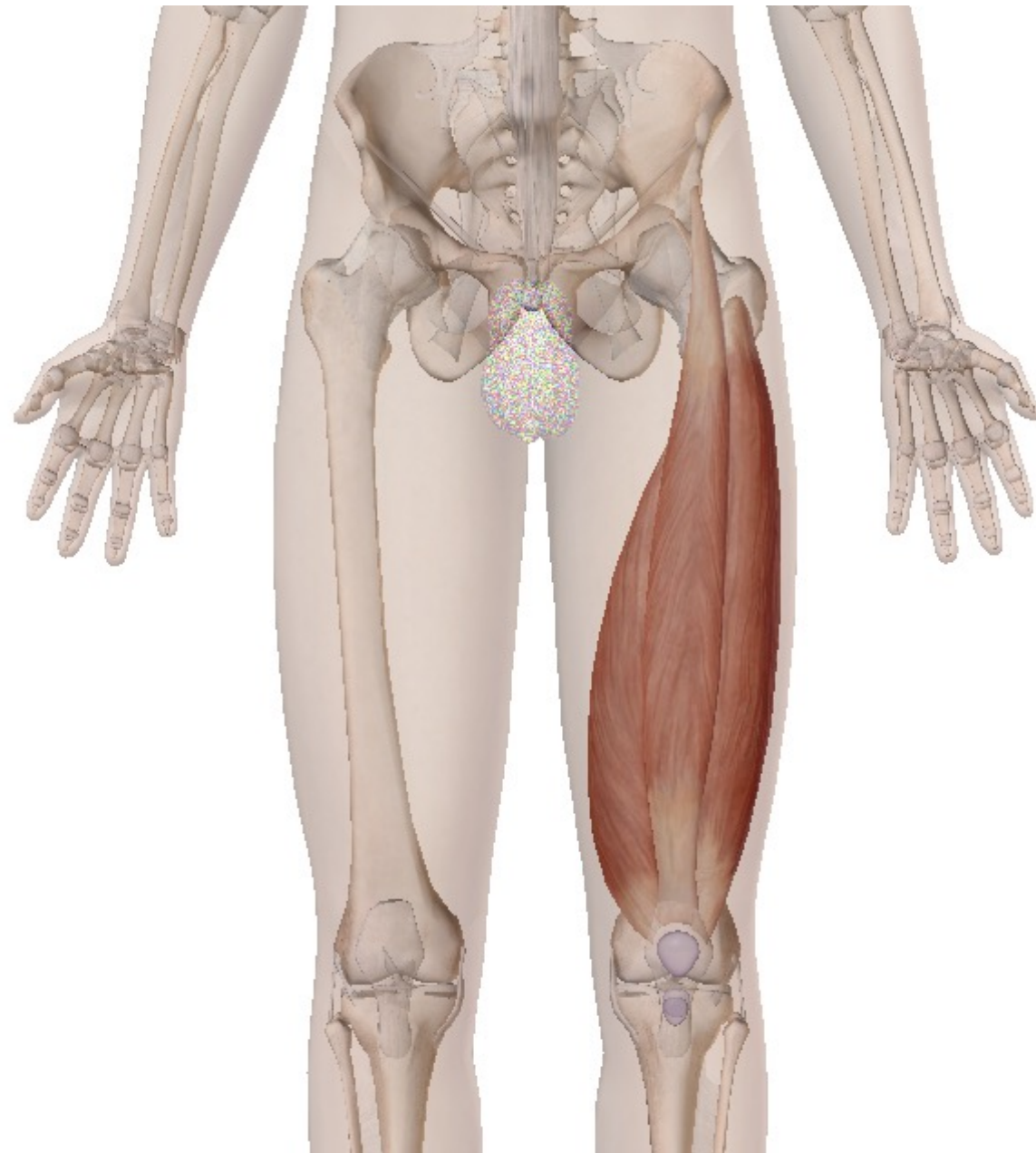

Fibulaires - Vessie



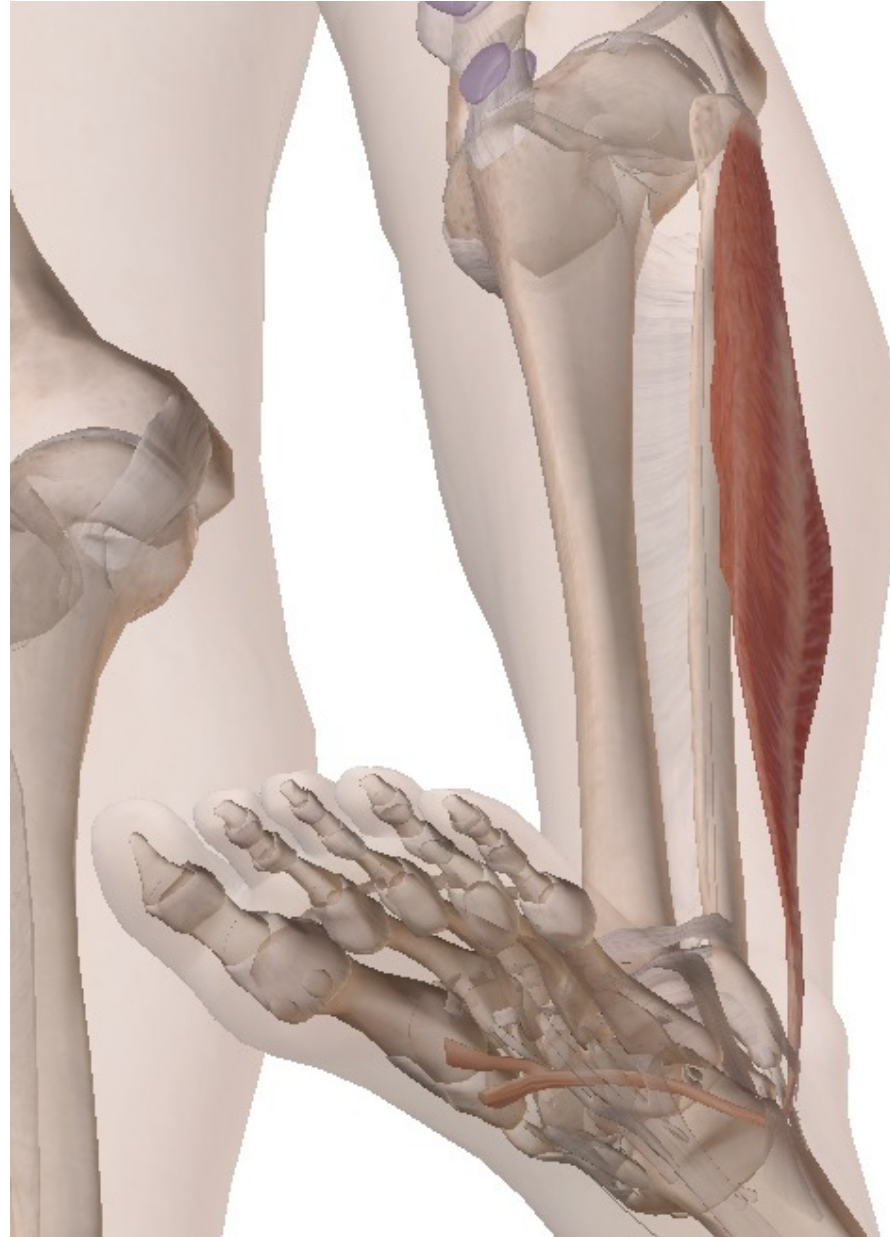

Grand Psoas - Rein



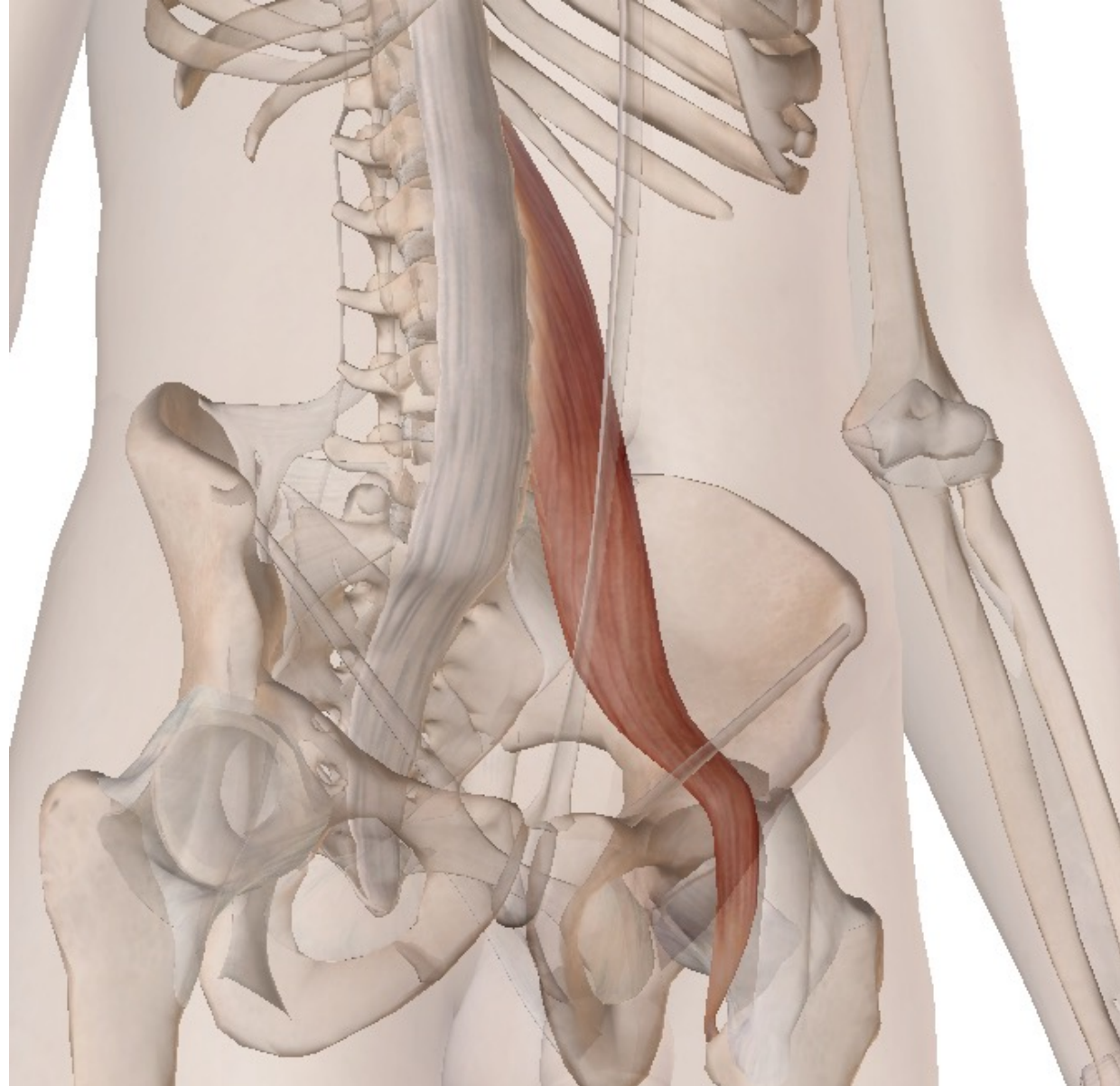

Moyen Glutéal – Maître du coeur



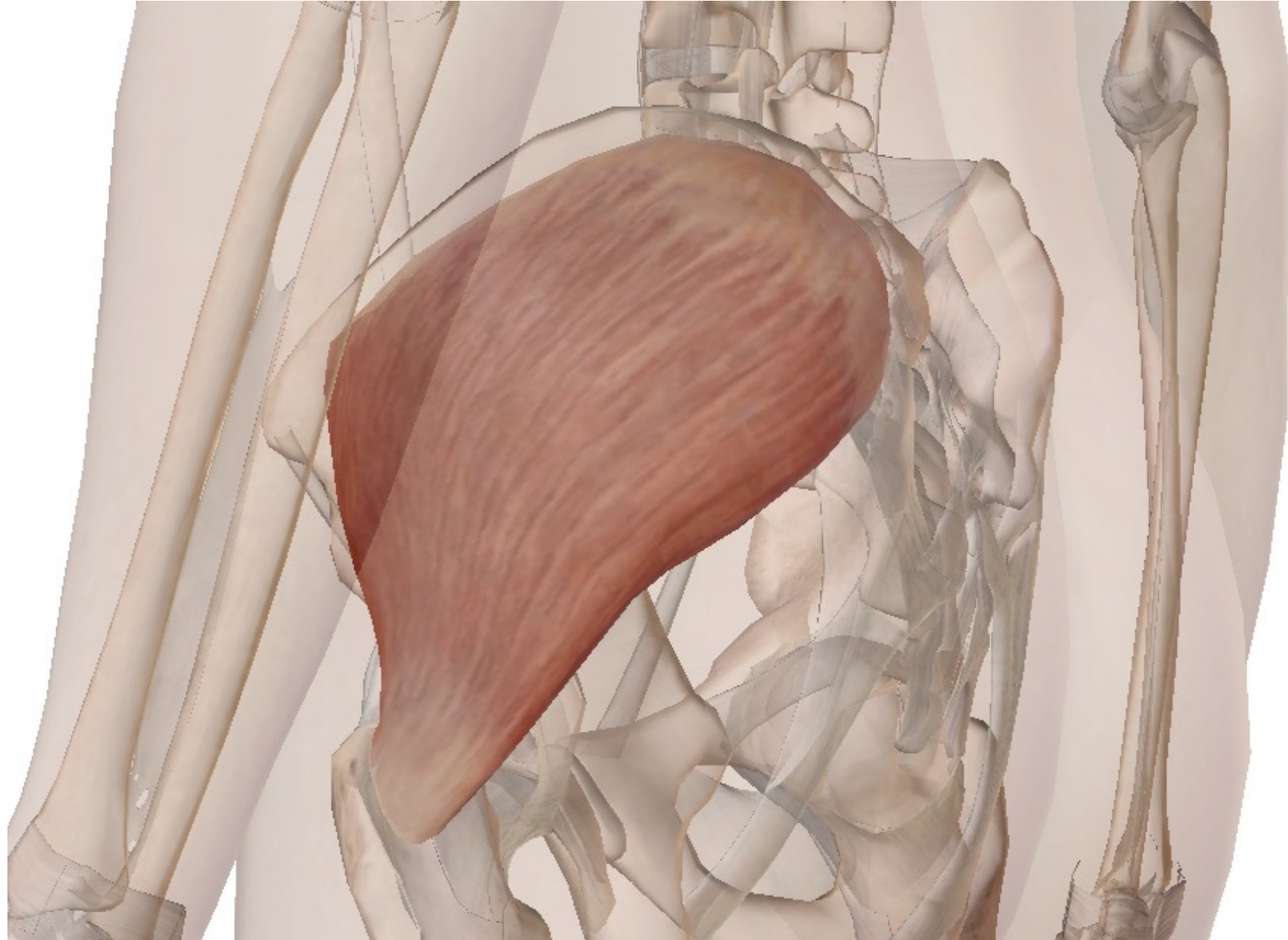

Petit Rond – Triple Réchauffeur



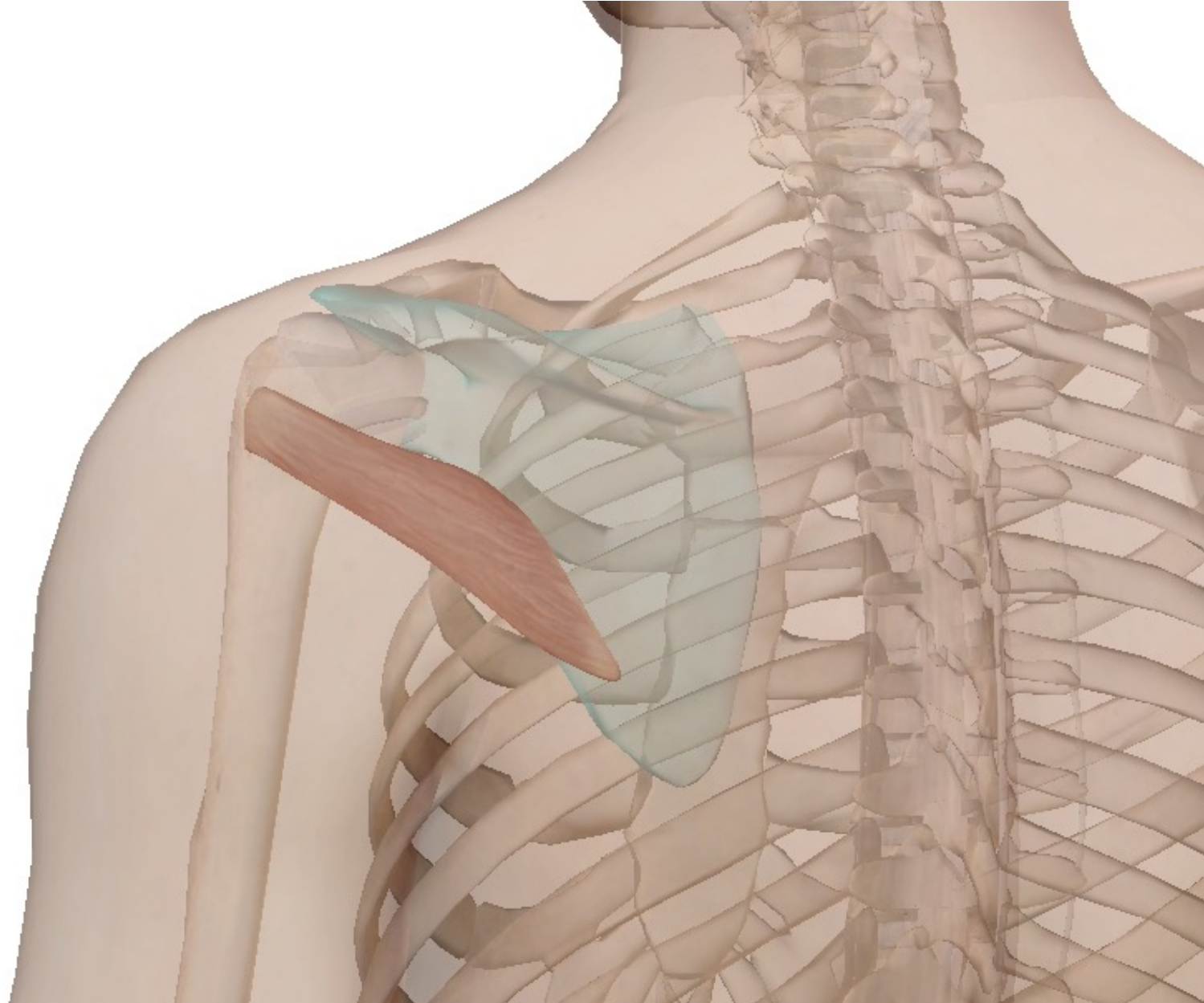

Deltoïde Antérieur – Vésicule Biliaire



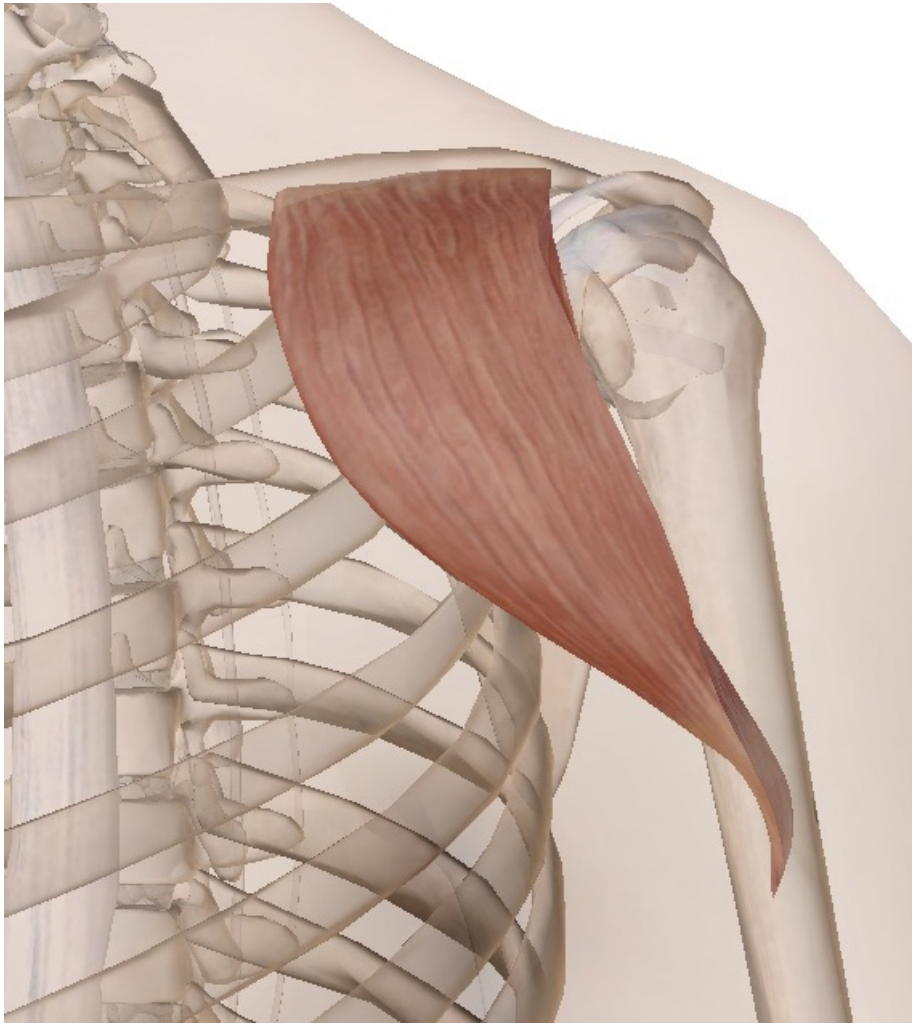

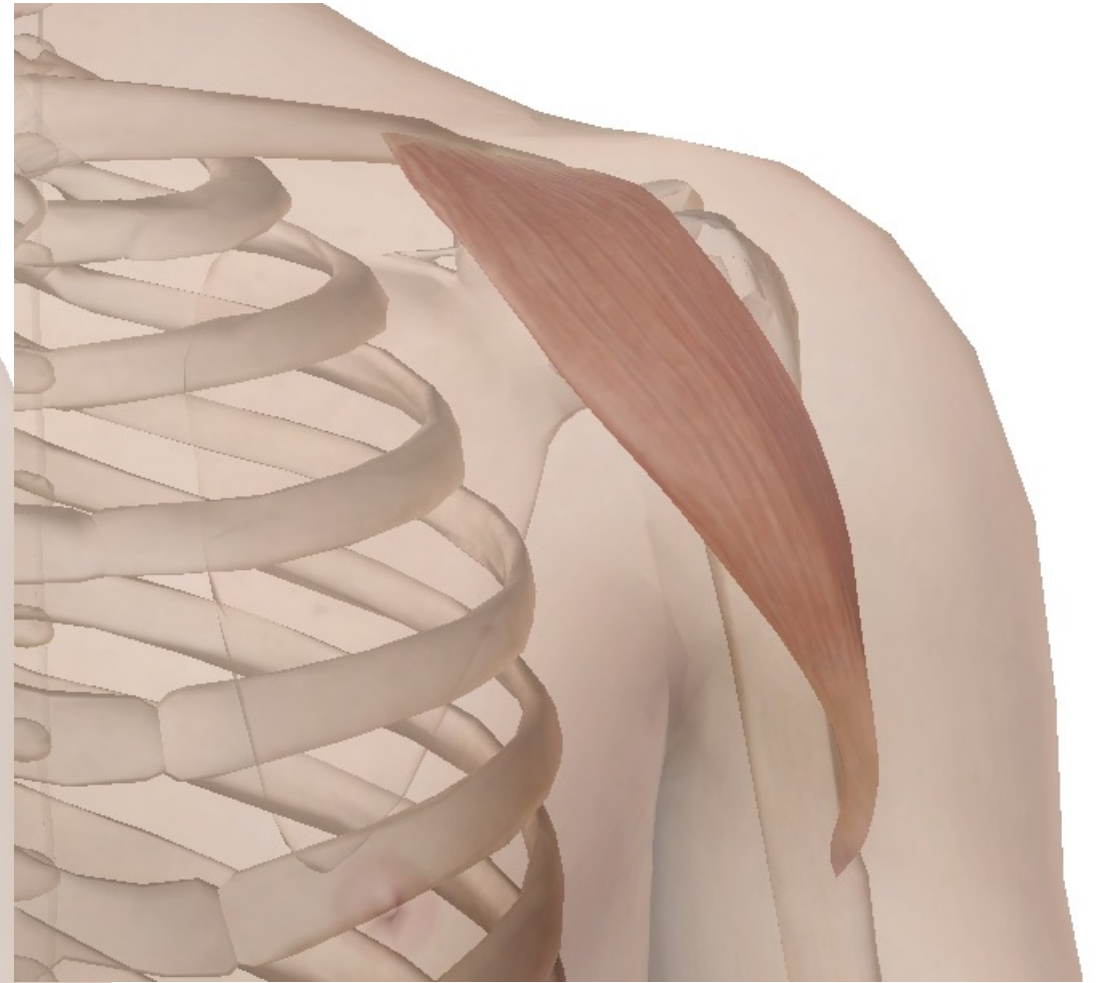

Grand Pectoral Sternal - Foie



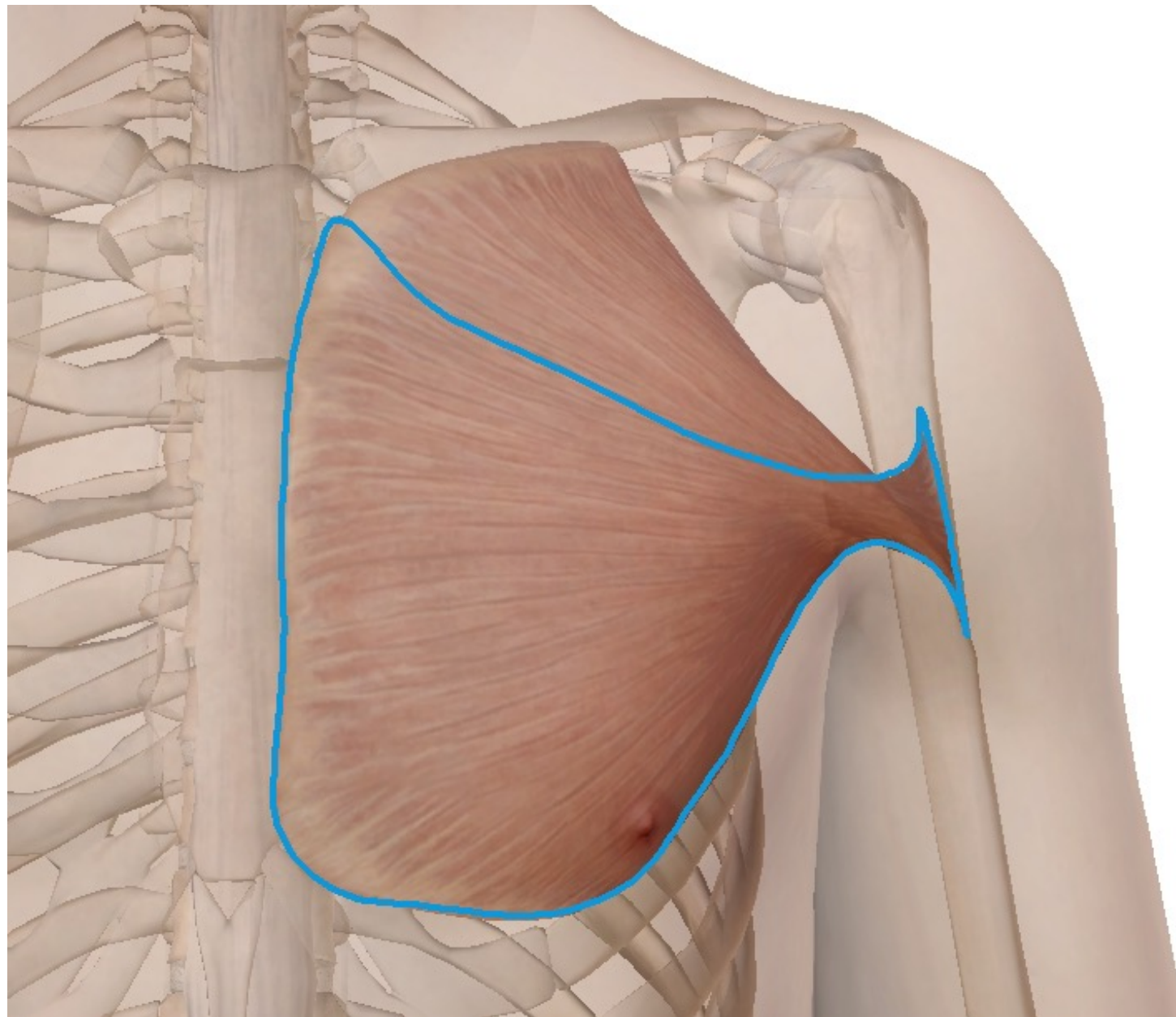

Dentelé Antérieur - Poumon



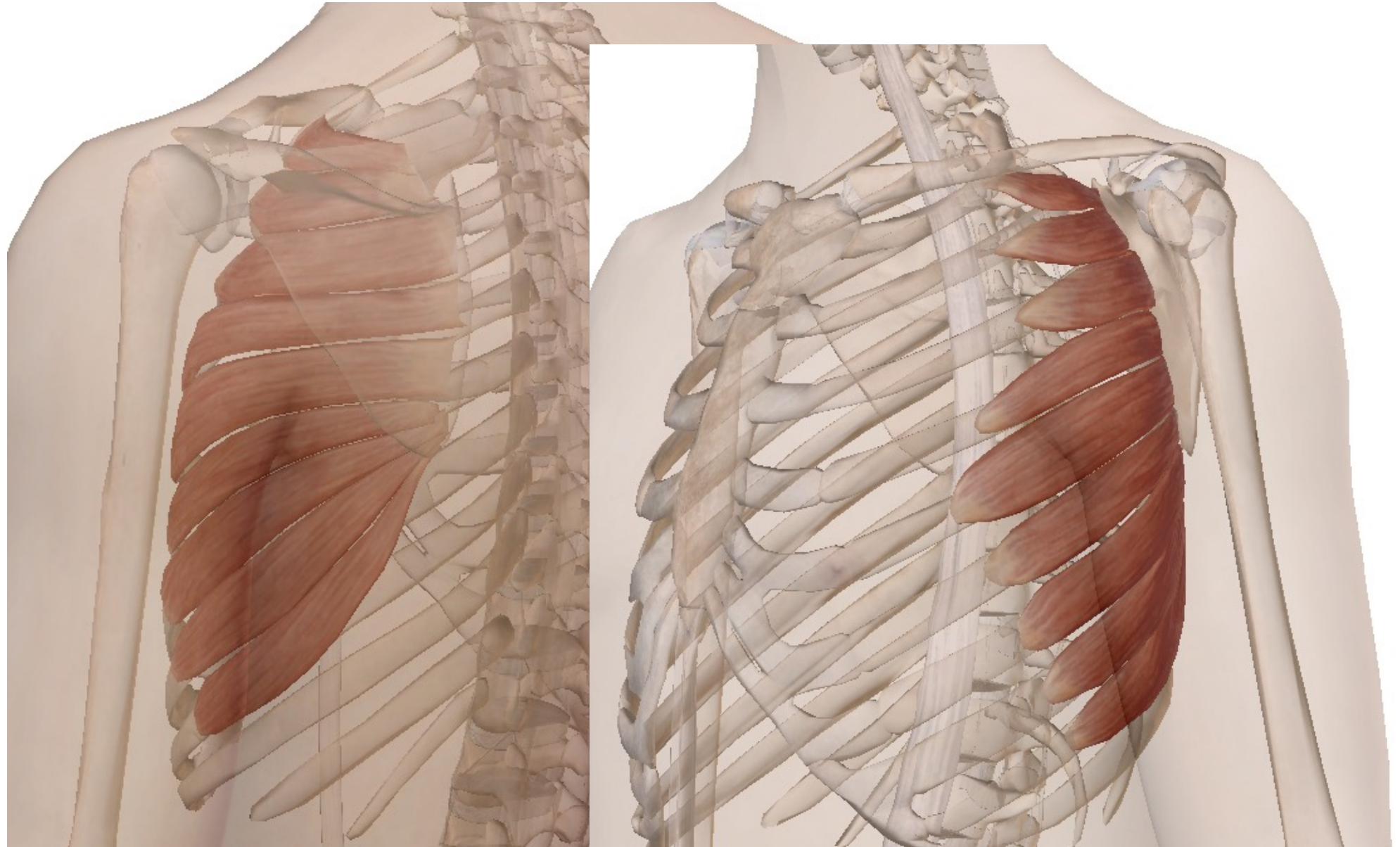

Tenseur du Fascia Lata – Gros Intestin

